All muscles are innervated by the facial N on the underneath surface except for the levator angularis oris, buccinators and mentalis muscles





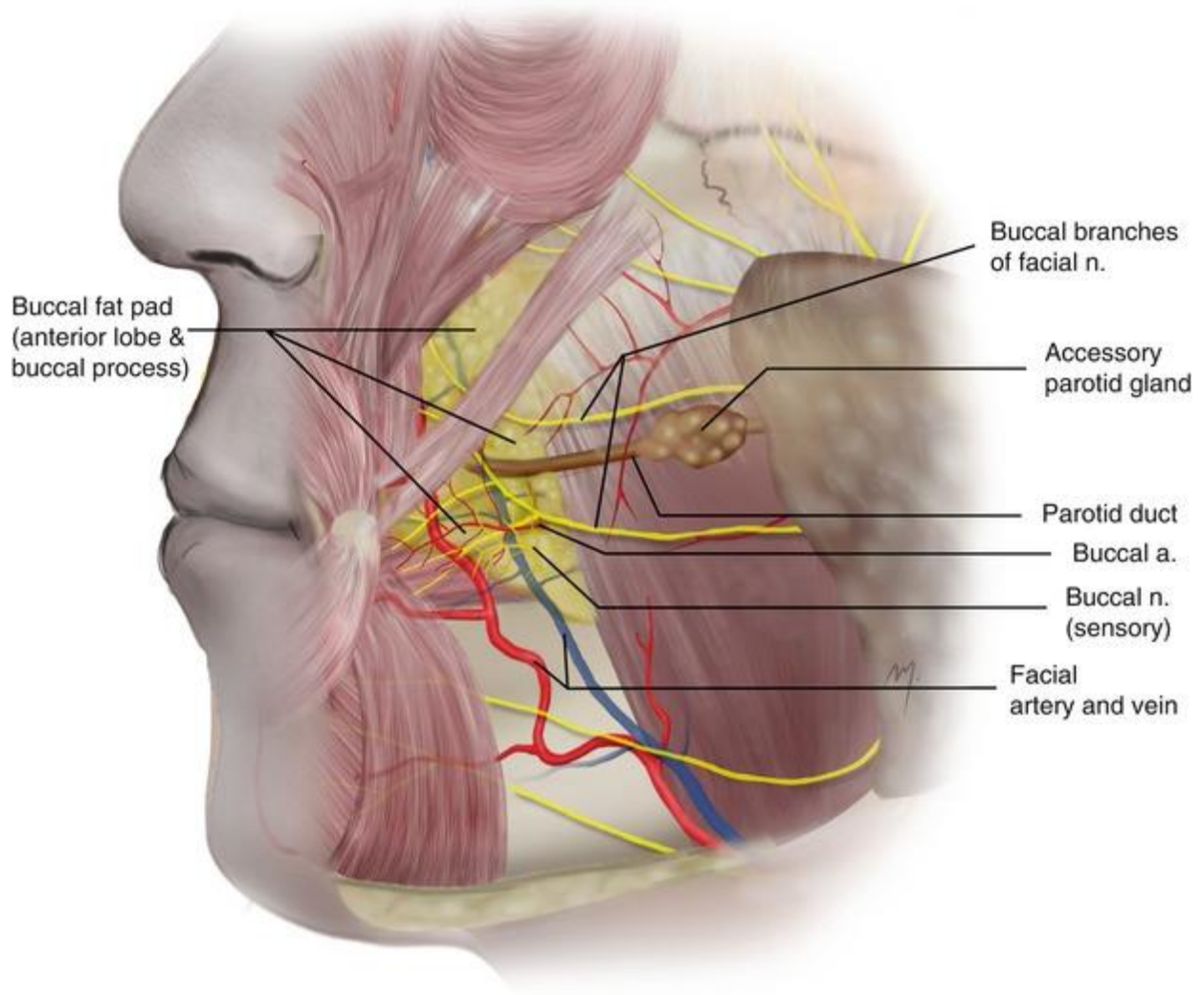

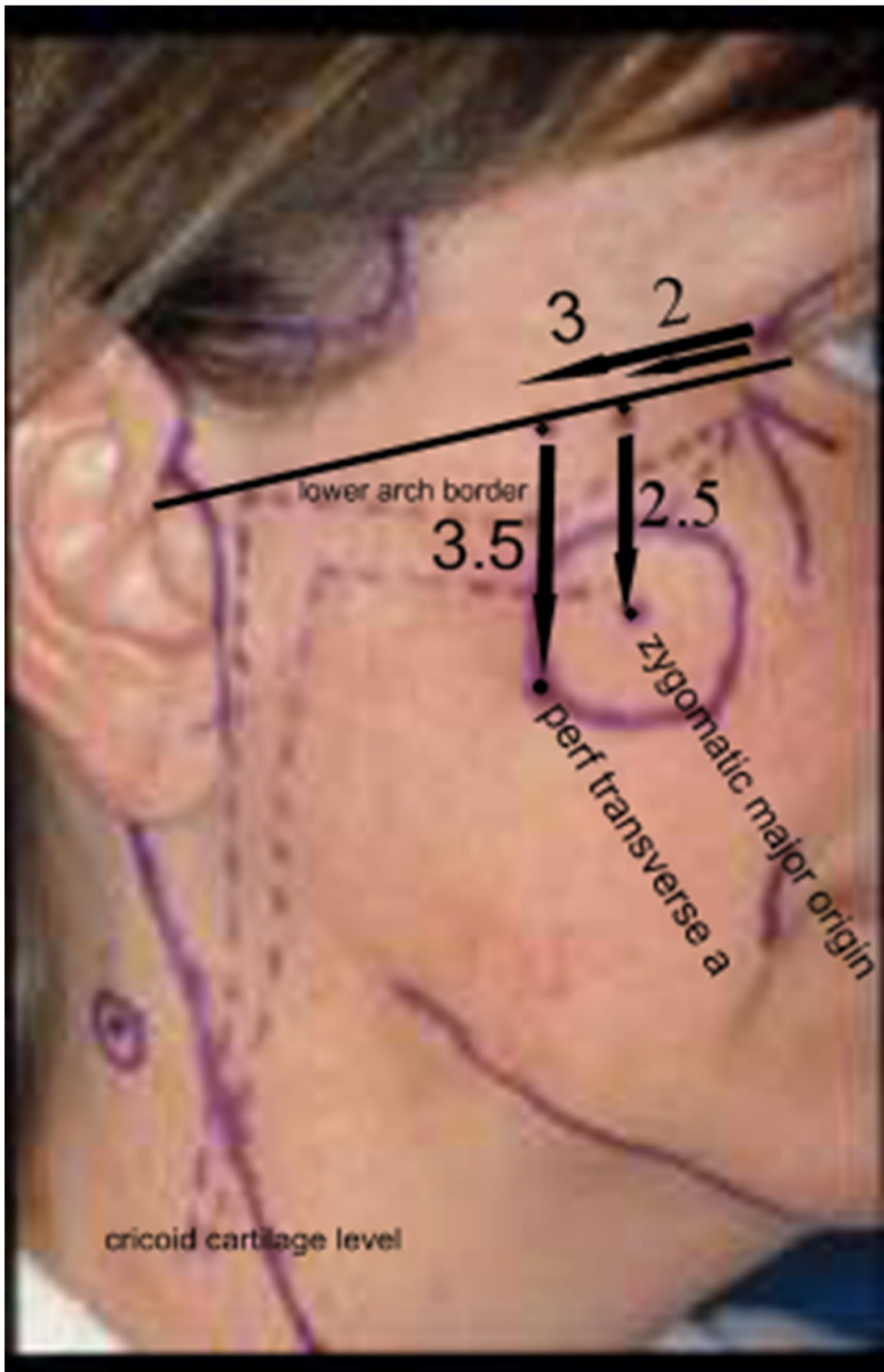

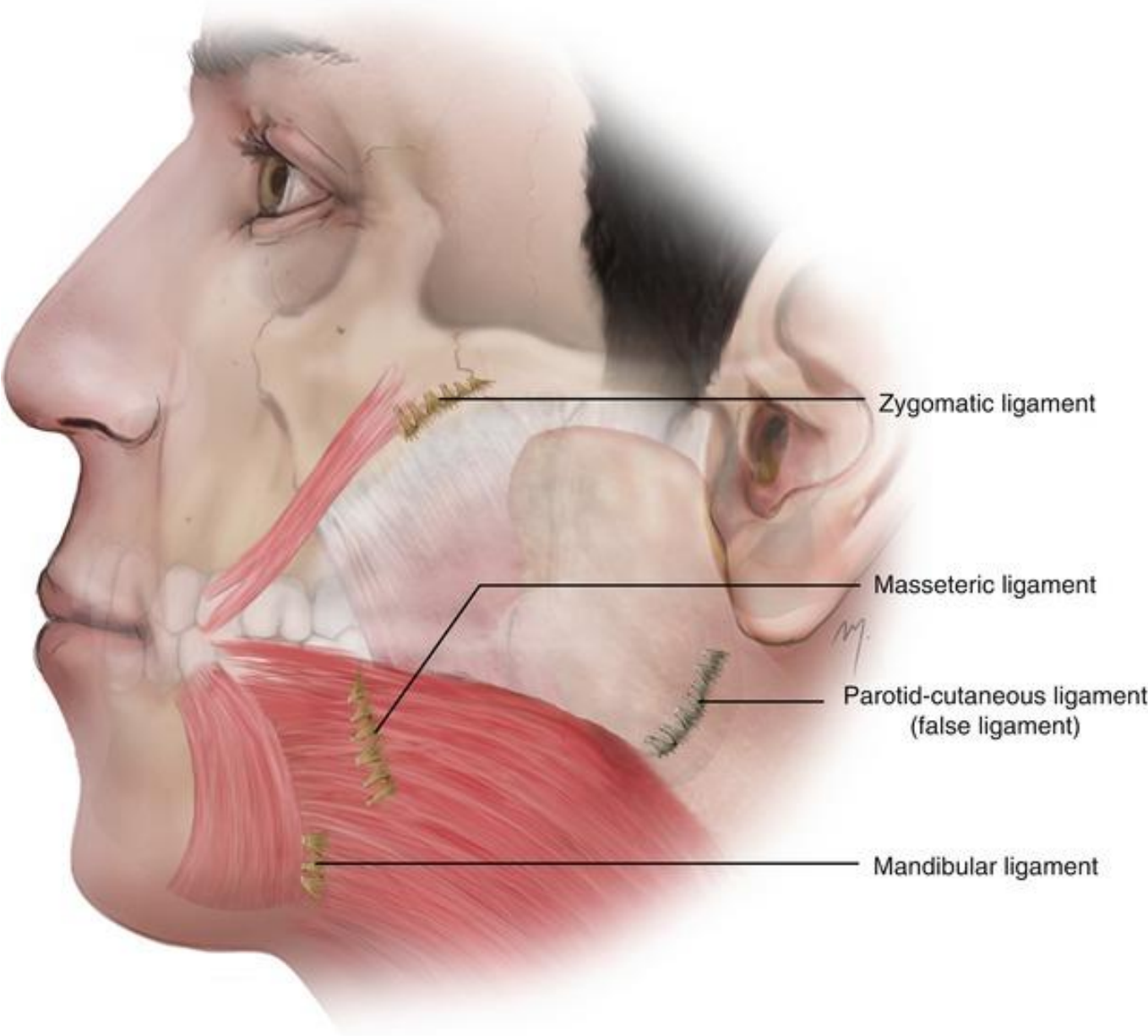

Zygomatic ligament

Masseteric ligament

Parotid-cutaneous ligament
(false ligament)

Mandibular ligament

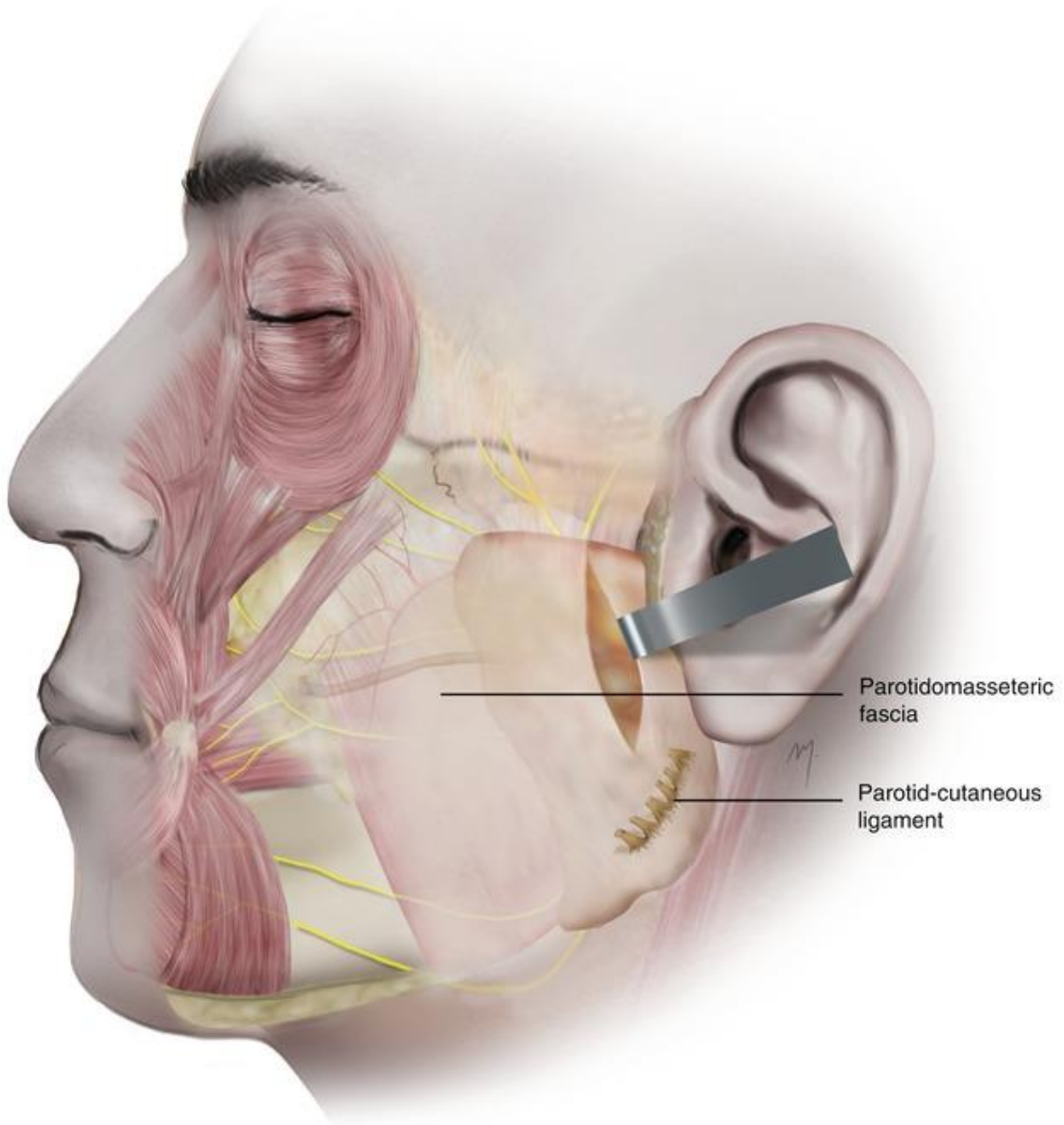

Parotidomasseteric fascia

Parotid-cutaneous ligament

Superficial arteries and veins of face and scalp











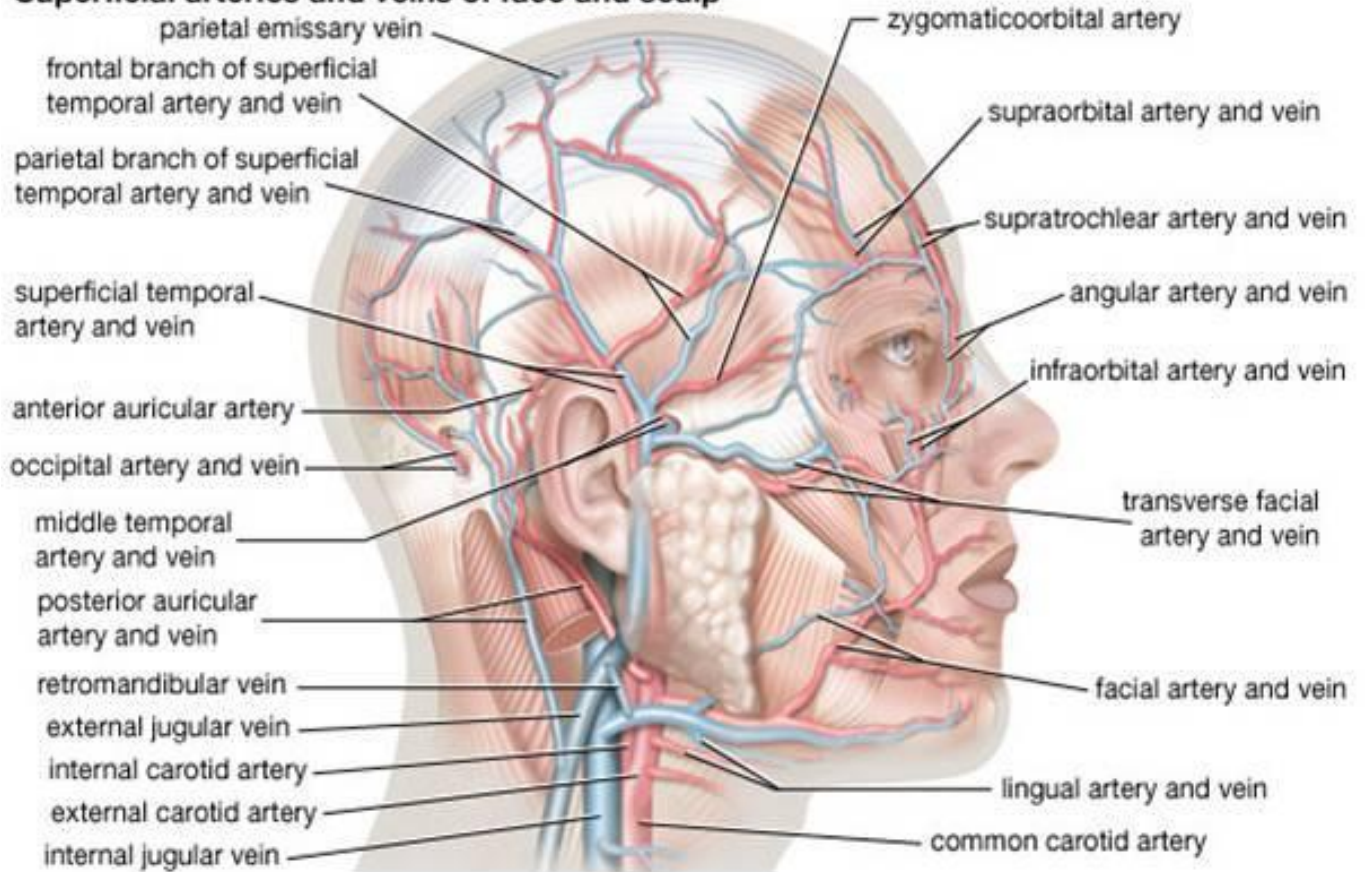

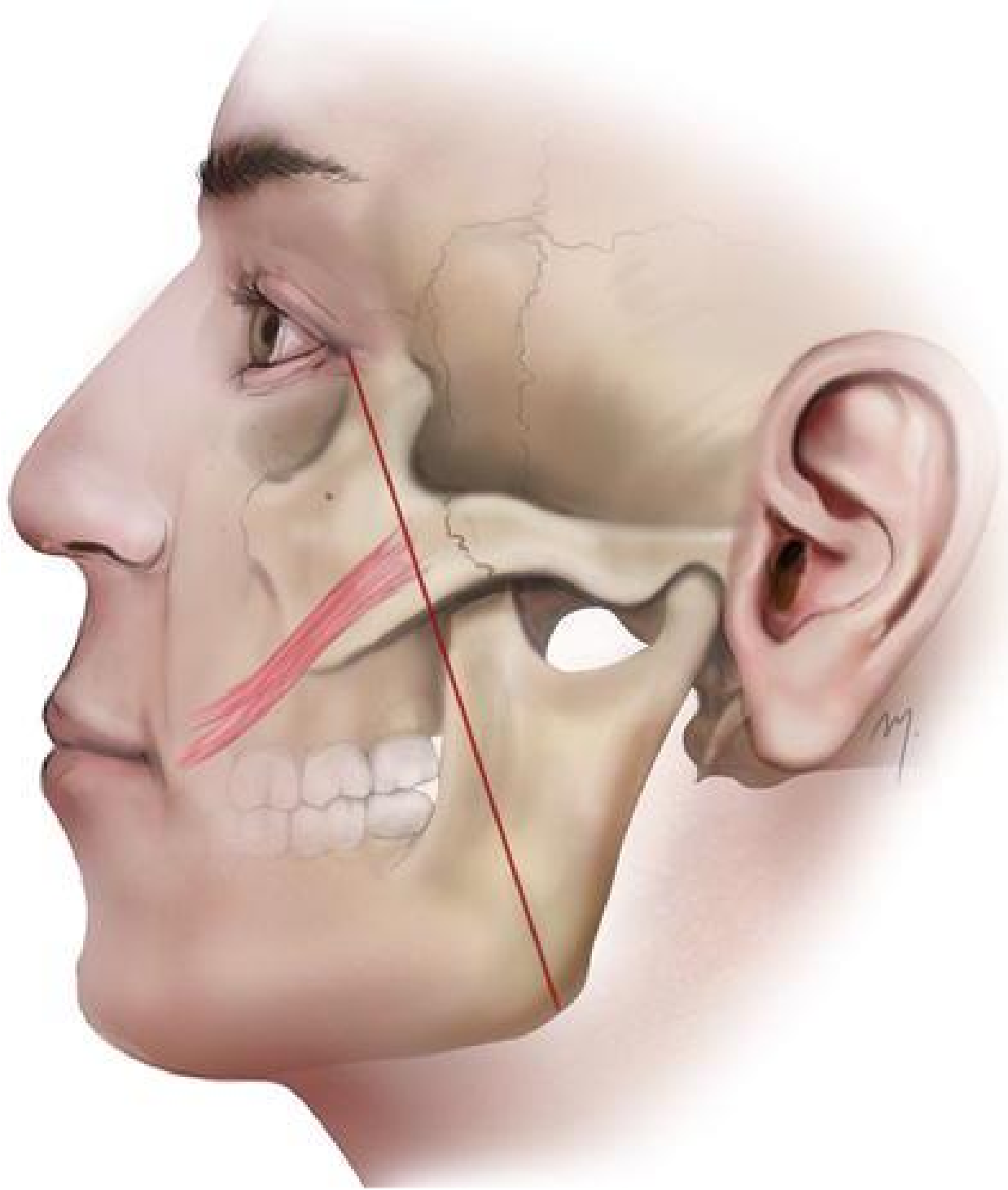

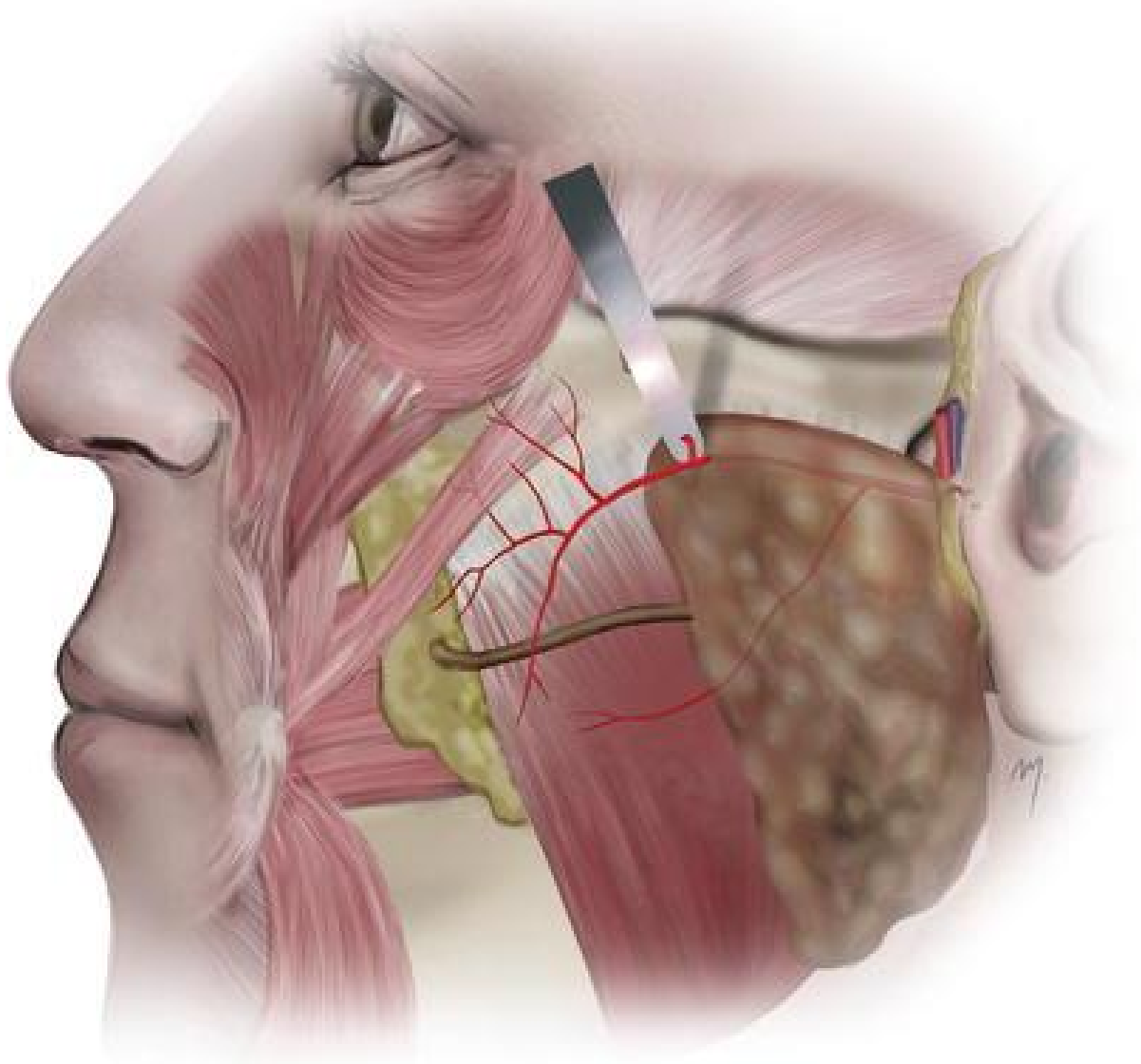

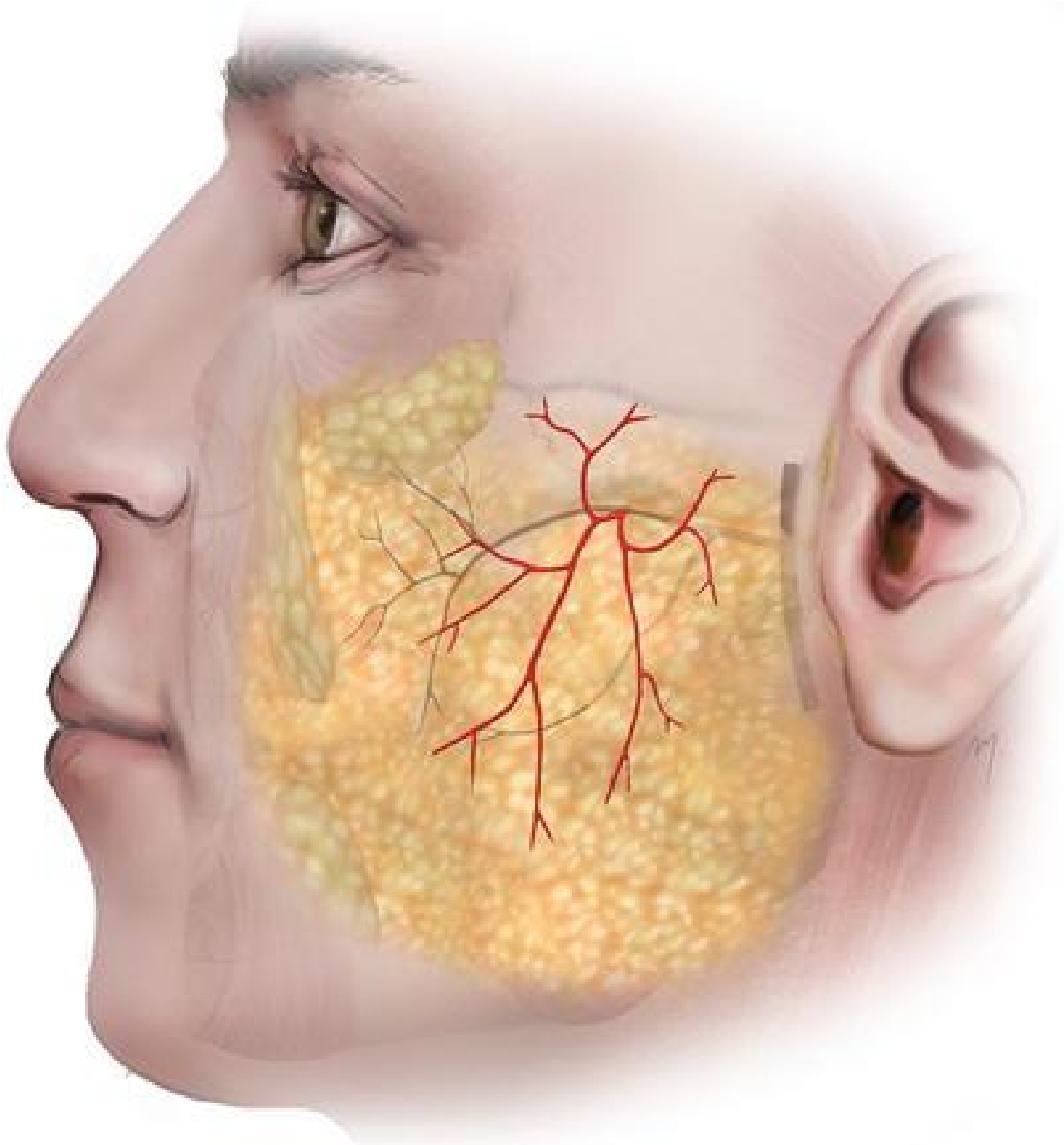

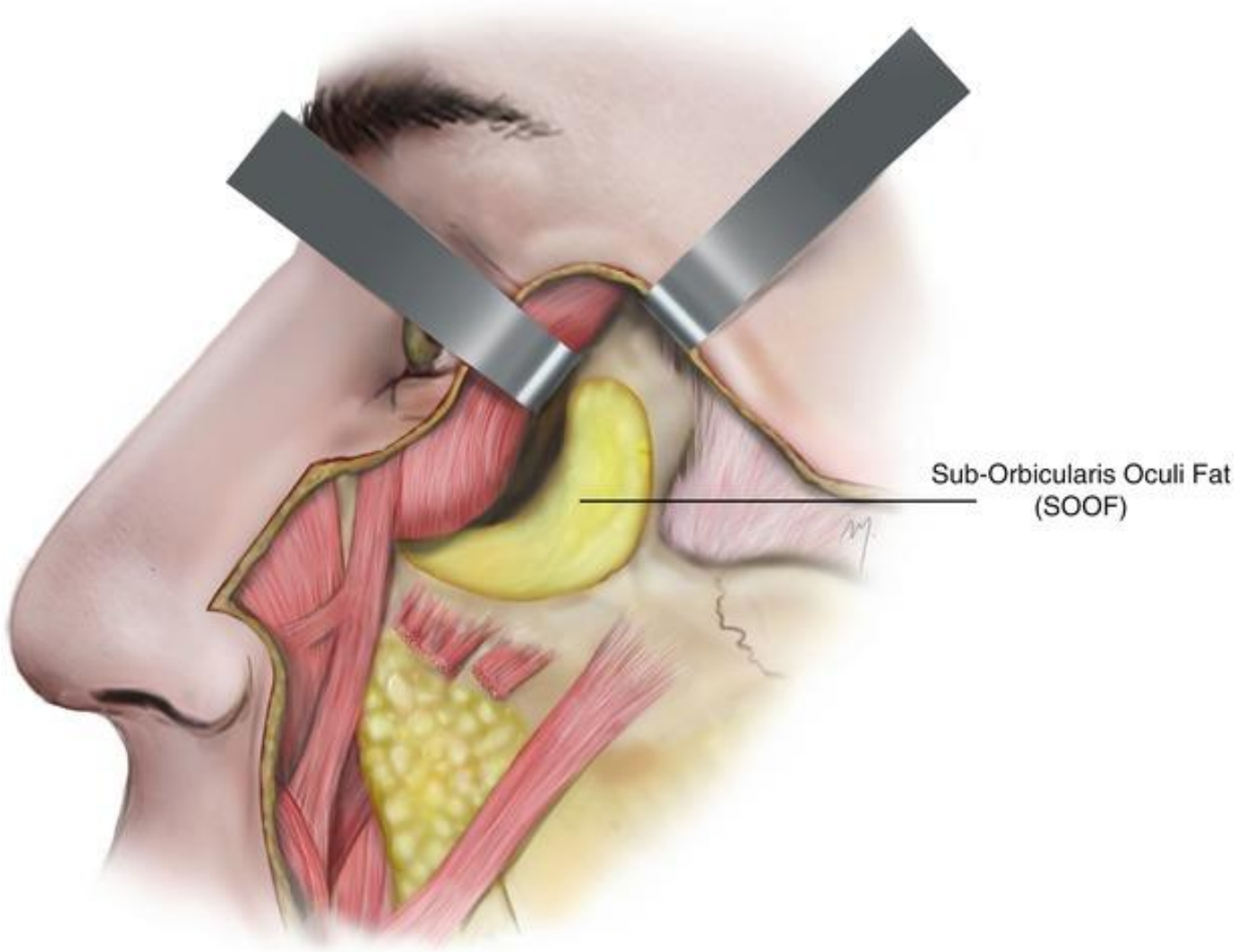

Sub-Orbicularis Oculi Fat
(SOOF)

